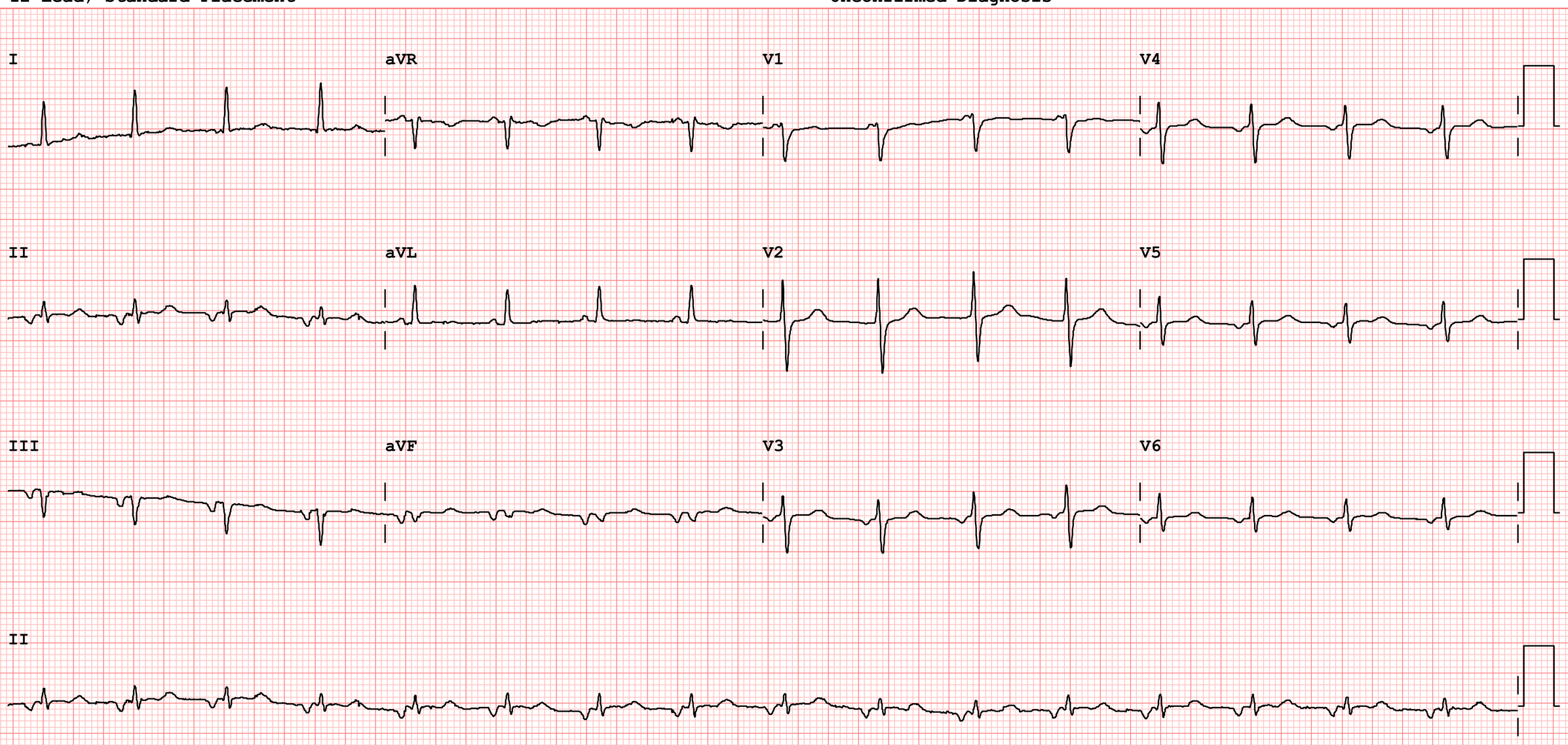
THAKKALAPALLAY MANGAPATHI RAO 19/09/2020 11:31:13

71 Years Male SRINIVASA HEART CENTRE,HNK,WGL.

Rate	98	. SINUS OR ECTOPIC ATRIAL RHYTHM	P axis (-45,135)
RR	612	. SHORT PR INTERVAL	PR <110mS
PR	95	. NONSPECIFIC INTRAVENTRICULAR CONDUCTION DELAY	QRSd >115mS, not LBBB/RBBB
QRSD	137	. MINIMAL ST ELEVATION, INFERIOR LEADS	ST >0.06mV, II III aVF
QT	385		
QTcB	492		
QTcF	453		
--AXIS--			
P	258		
QRS	16		
T	56		

- ABNORMAL ECG -

12 Lead; Standard Placement Unconfirmed Diagnosis



Device: Speed: 25 mm/sec Limb: 10 mm/mV Chest: 10.0 mm/mV F 60~ 0.15-150 Hz 100B CL P?